

Scrofuloderma

Scrofuloderma is a skin condition caused by tuberculous involvement of the skin by direct extension, usually from underlying tuberculous lymphadenitis.^{[2]:335}

See also

- [Scrofula](#)
- [Skin lesion](#)
- [List of cutaneous conditions](#)

References

- Rapini, Ronald P.; Bologna, Jean L.; Jorizzo, Joseph L. (2007). *Dermatology: 2-Volume Set*. St. Louis: Mosby. pp. Chapter 74. ISBN 978-1-4160-2999-1.
- James, William D.; Berger, Timothy G.; et al. (2006). *Andrews' Diseases of the Skin: clinical Dermatology*. Saunders Elsevier. ISBN 0-7216-2921-0.

External links

- Media related to Scrofuloderma at Wikimedia Commons

Scrofuloderma

Other names Tuberculosis cutis colliquativa^[1]



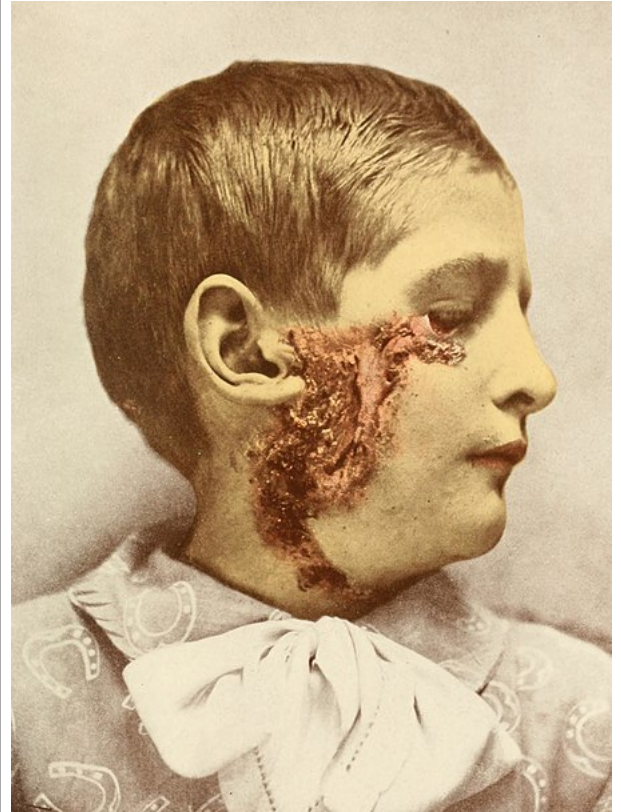

Specialty [Dermatology](#), [Infectious disease](#)

Classification **ICD-10:** [A18.4](https://icd.who.int/browse10/2019/en#/A18.4) (<https://icd.who.int/browse10/2019/en#/A18.4>) (ILDS [A18.462](#))

Retrieved from "<https://en.wikipedia.org/w/index.php?title=Scrofuloderma&oldid=994523703>"

This page was last edited on 16 December 2020, at 04:15 (UTC).

Text is available under the Creative Commons Attribution-ShareAlike License; additional terms may apply. By using this site, you agree to the Terms of Use and Privacy Policy. Wikipedia® is a registered trademark of the Wikimedia Foundation, Inc., a non-profit organization.